Cortes de Cerebro

Autores:
Valeria A Forlizzi
Eduardo A Pró

Diseño:
Fernando M Forlizzi

v.2002.b

Corte sagital de encéfalo

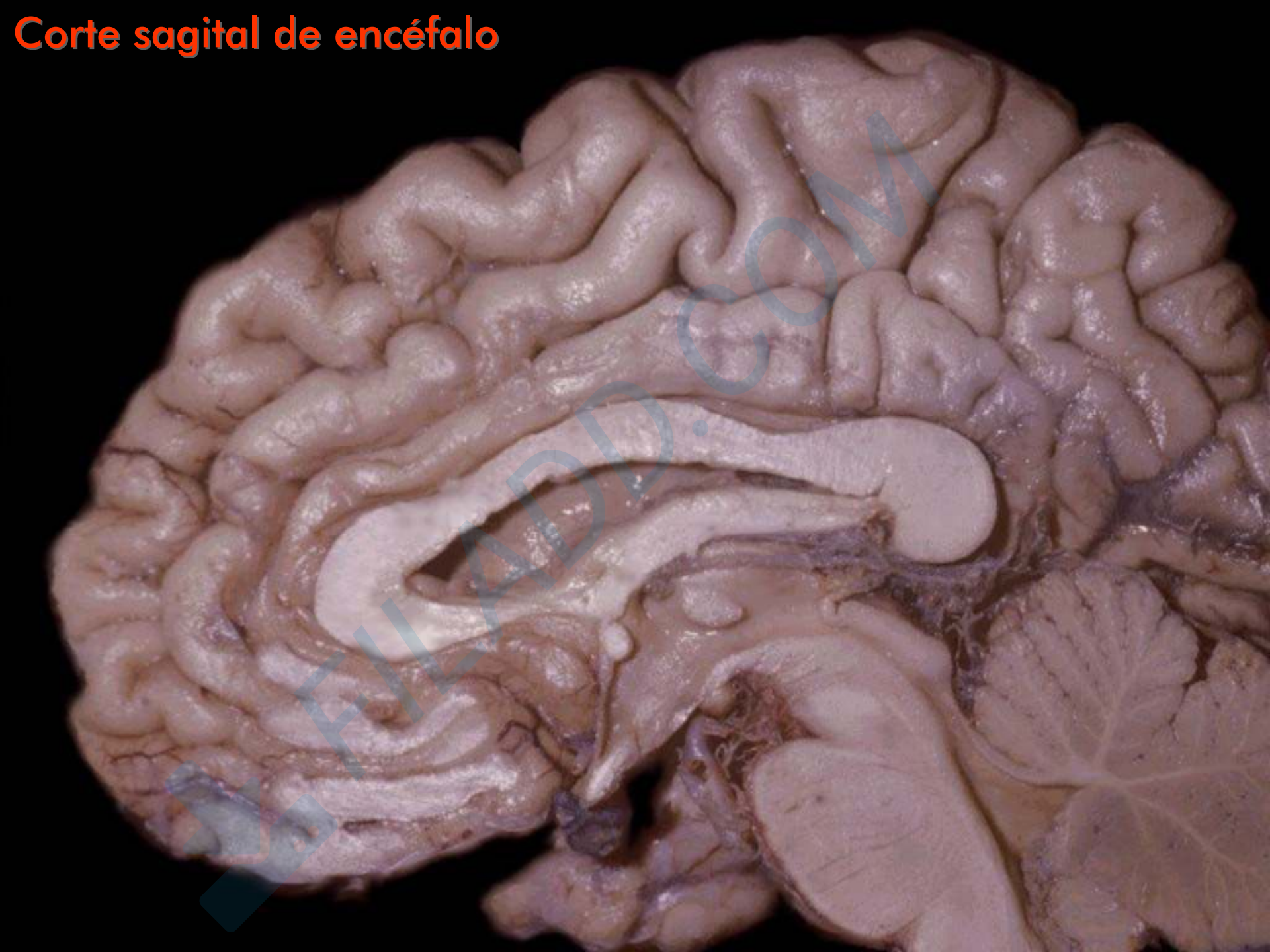

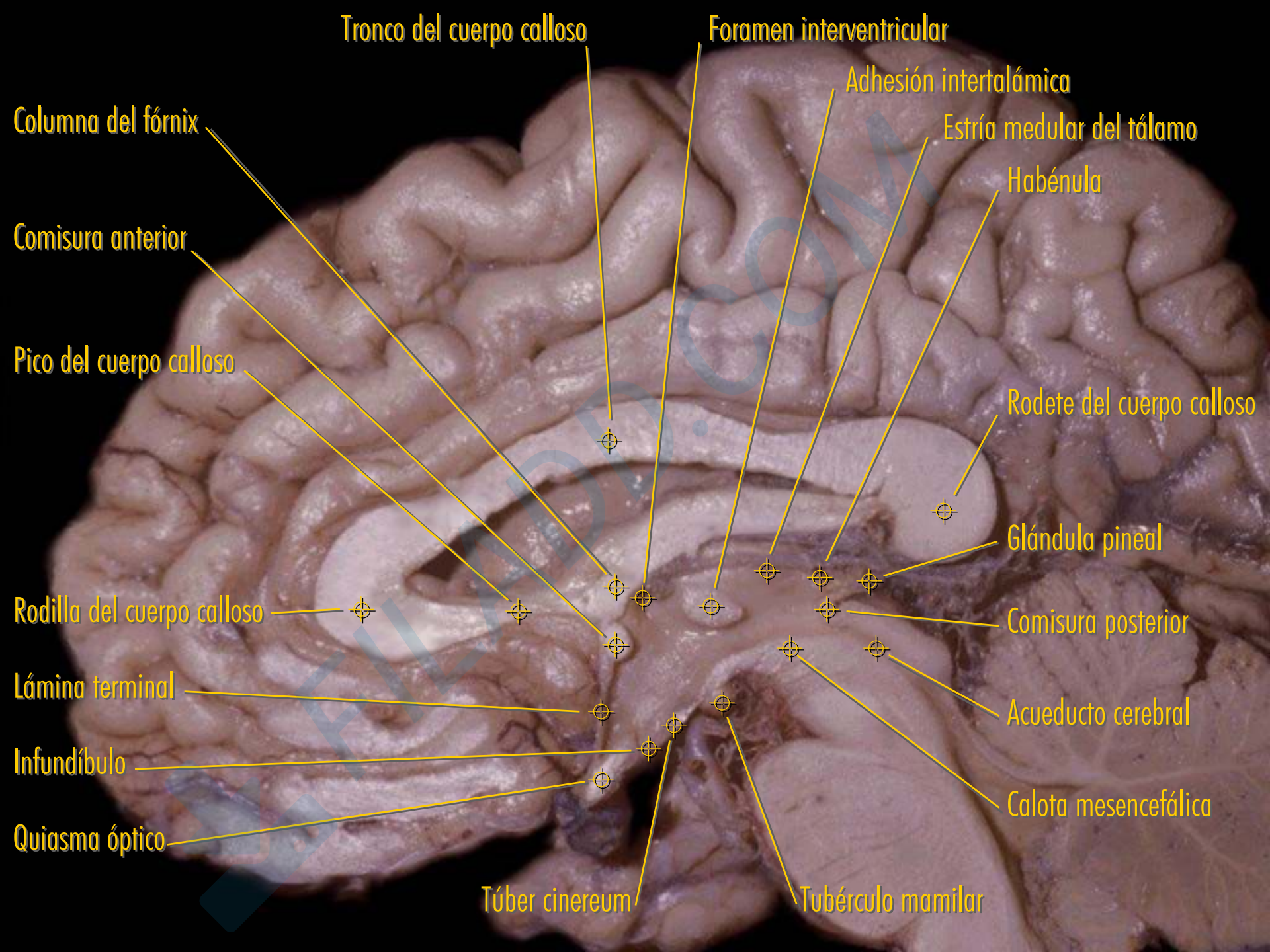
Tronco del cuerpo calloso
Foramen interventricular
Adhesión intertalámica
Estría medular del tálamo
Habénula
Columna del fórnix
Comisura anterior
Pico del cuerpo calloso
Rodete del cuerpo calloso
Glándula pineal
Rodilla del cuerpo calloso
Comisura posterior
Lámina terminal
Acueducto cerebral
Infundíbulo
Calota mesencefálica
Quiasma óptico
Túber cinereum
Tubérculo mamilar

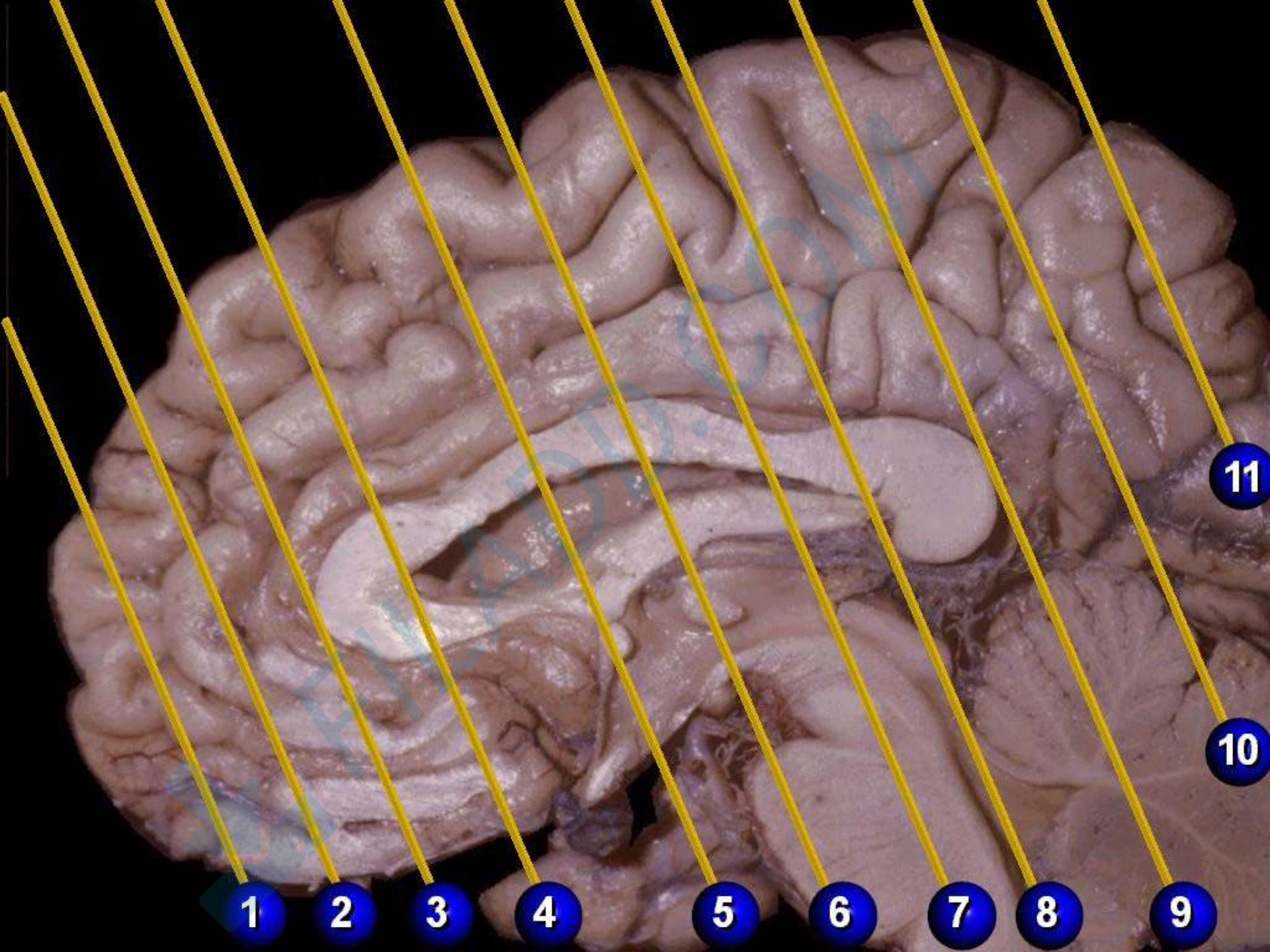
1
2
3
4
5
6
7
8
9
10
11

Corte prefrontal de Jakob

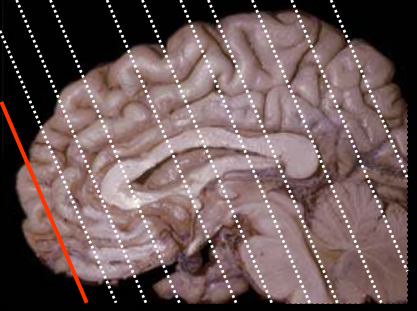

1

FILADD.COM

Corte prefrontal de Jakob

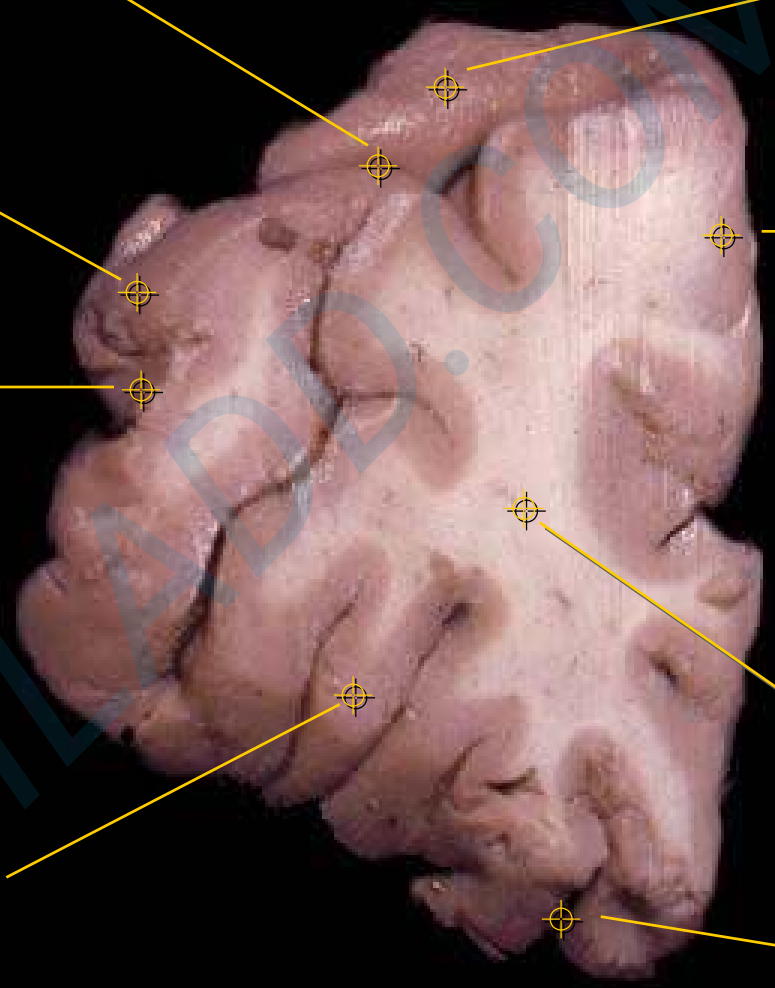

Surco frontal superior

Circunvolución frontal media

Surco frontal inferior

Circunvolución frontal inferior

Circunvolución frontal superior

Circunvolución frontal interna

Centro oval del lóbulo frontal

Surco orbitario interno

1

FILAD.COM

Corte frontal de Jakob

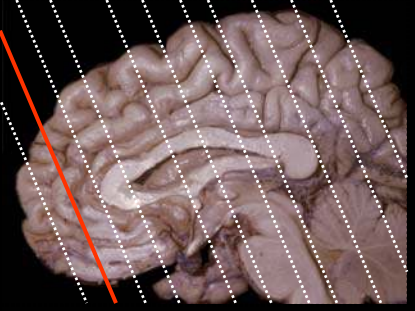

2

FILADD.COM

Corte frontal de Jakob

Circunvolución frontal superior

Surco frontal superior

Circunvolución frontal media

Surco frontal inferior

Circunvolución frontal inferior

Circunvolución frontal interna

Centro oval del lóbulo frontal

Surco orbitario interno

2

FILADD.COM

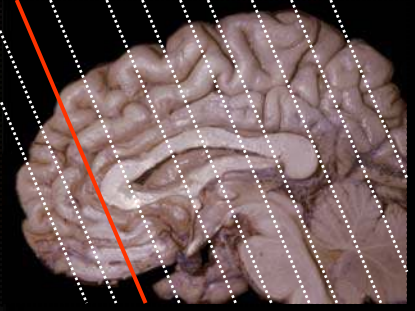

Corte precalloso de Jakob

FILADD.COM

Corte precalloso de Jakob

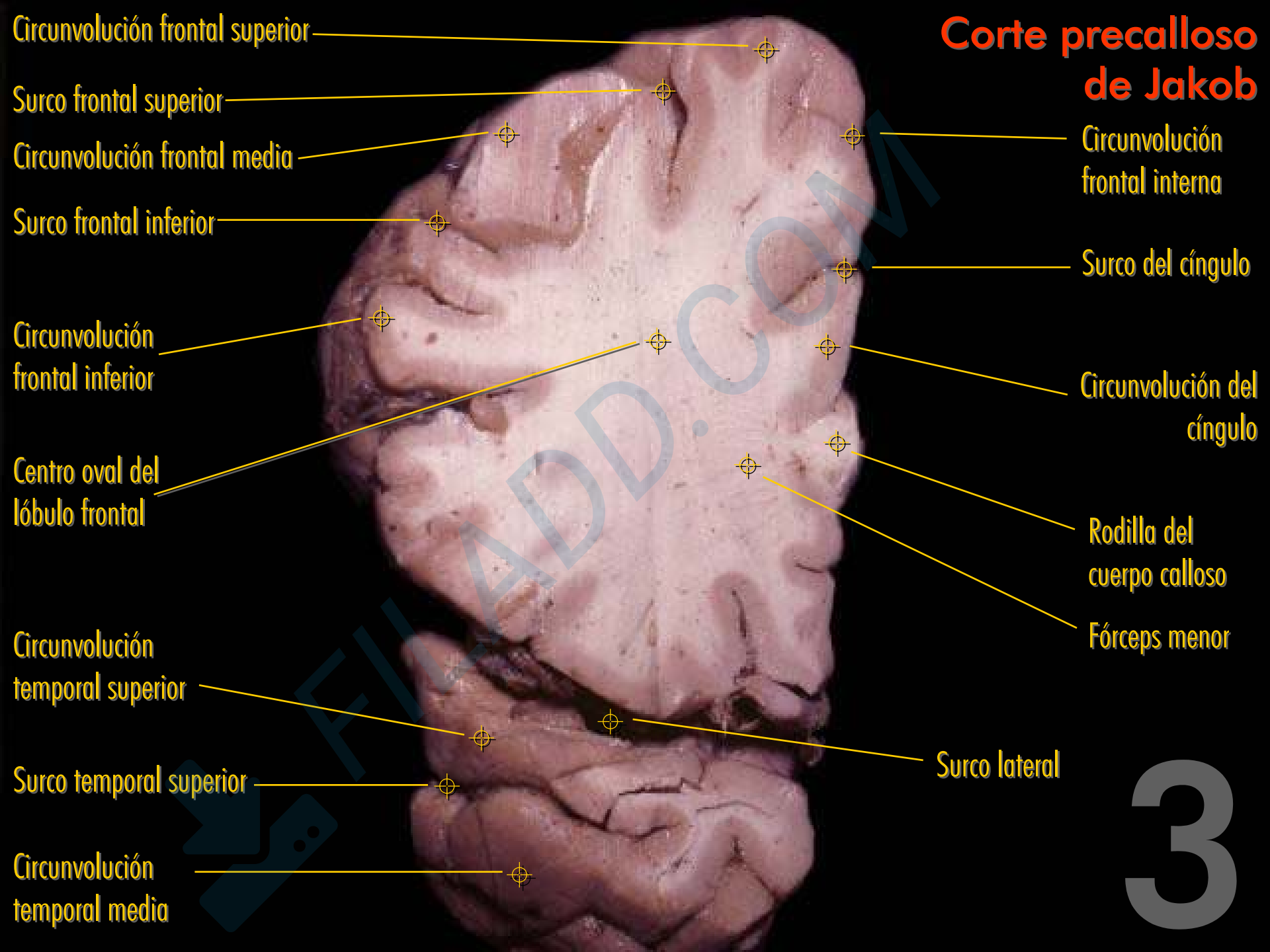

FUNADD.COM

3

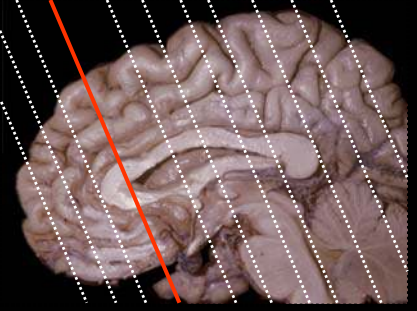

Corte anterocapsular de Jakob

HLADD.COM

Corte anterocapsular de Jakob

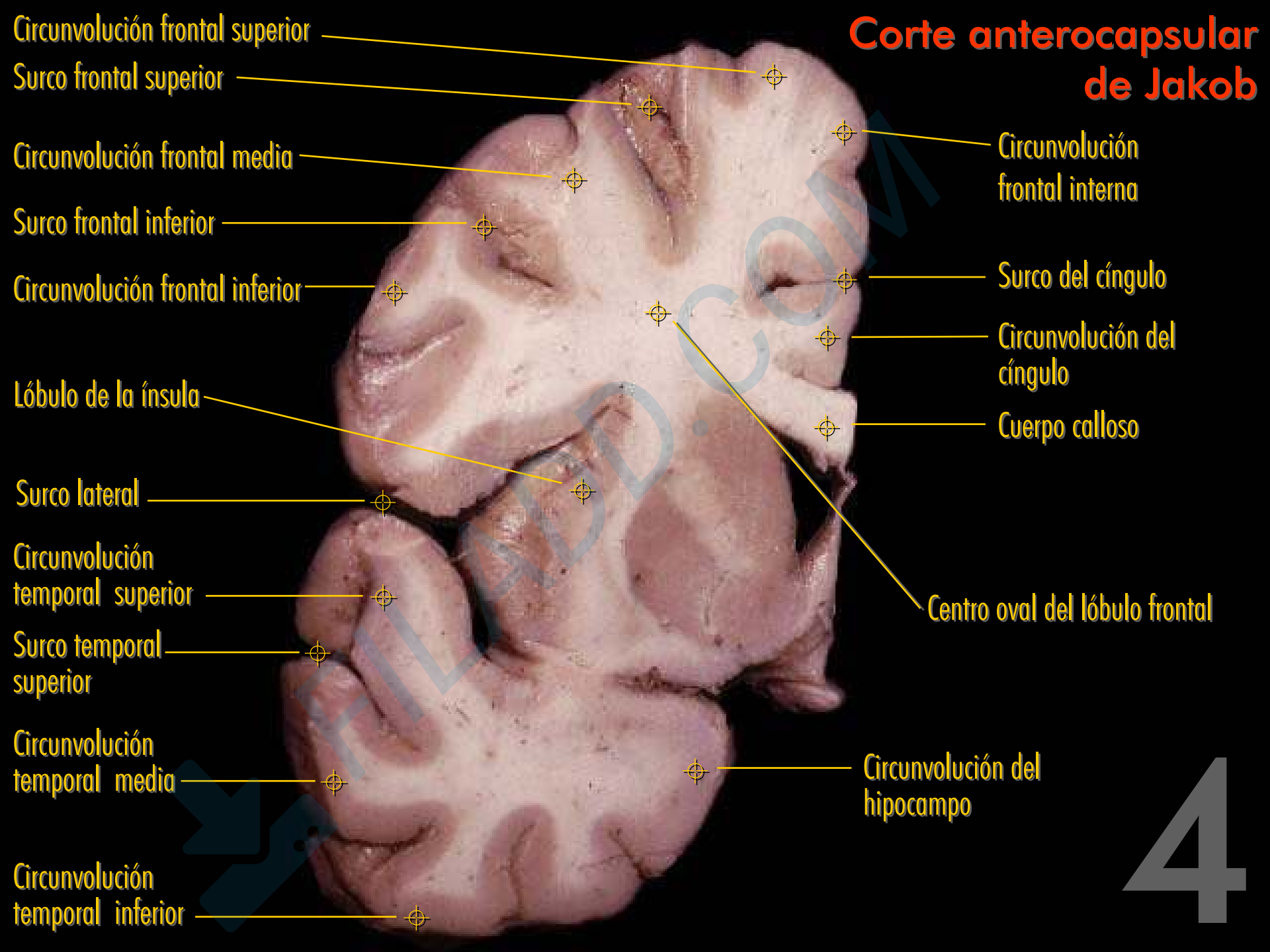

FILAD.COM

Corte anterocapsular de Jakob

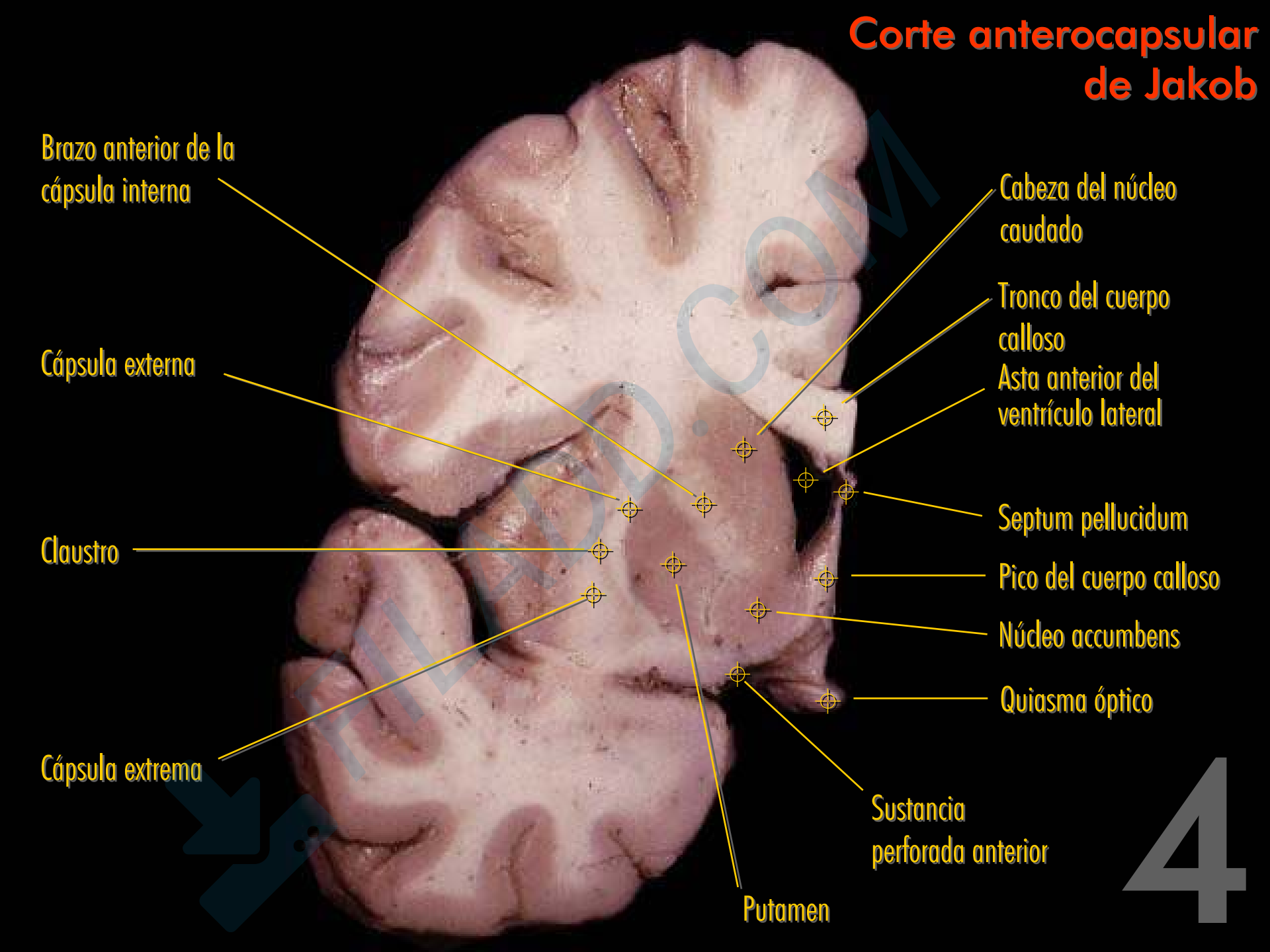

TLED.COM

4

Corte geniculocapsular de Jakob

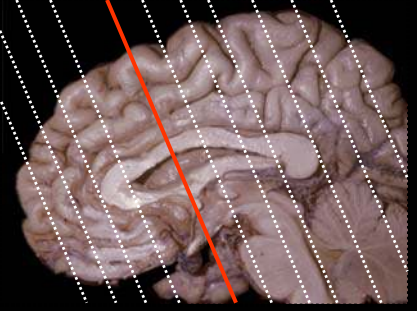

FILADD.COM

Corte geniculocapsular de Jakob

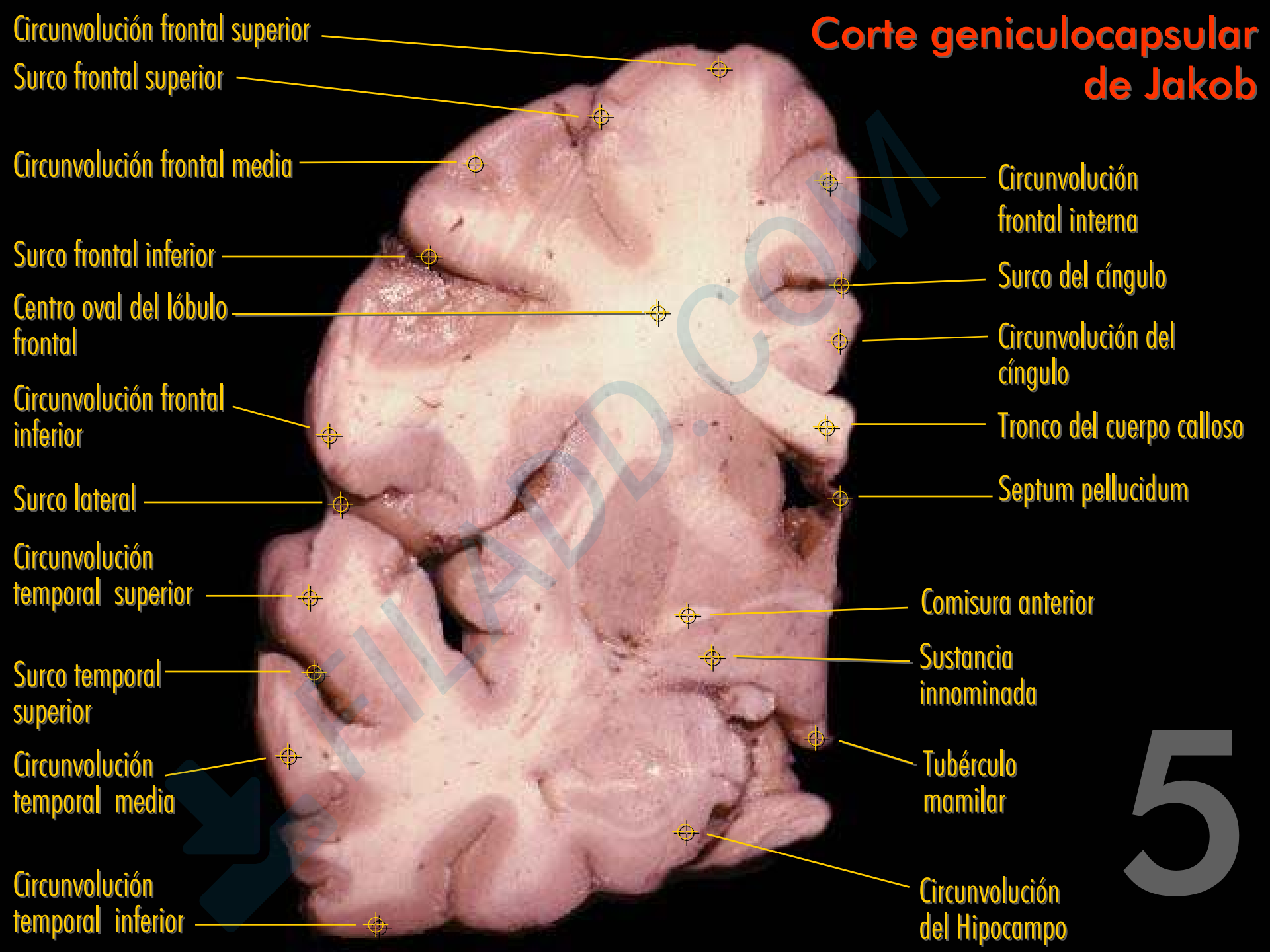

FILAD.COM

5

Corte geniculocapsular de Jakob

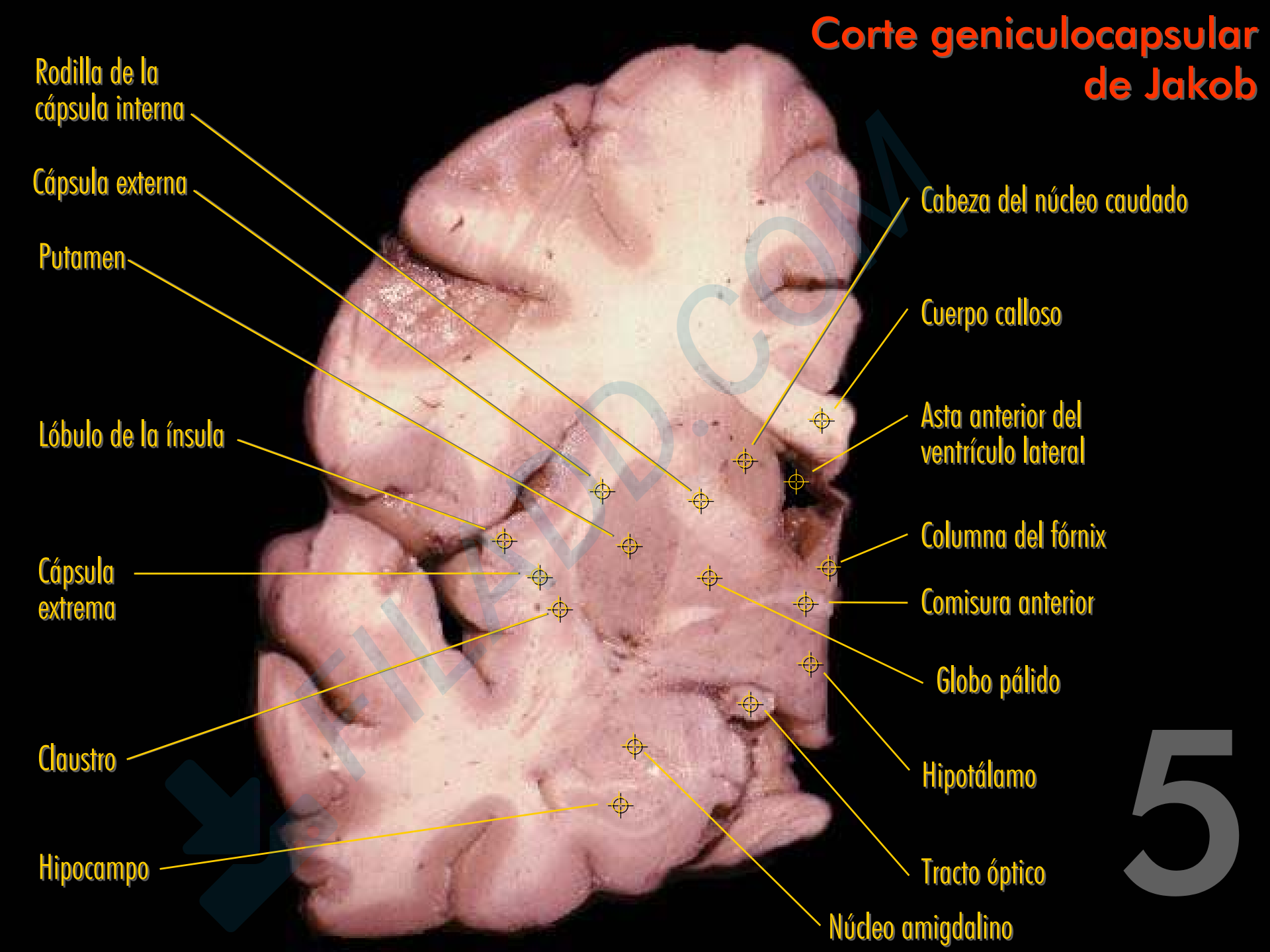

FILED.COM

5

Corte posterocapsular de Jakob

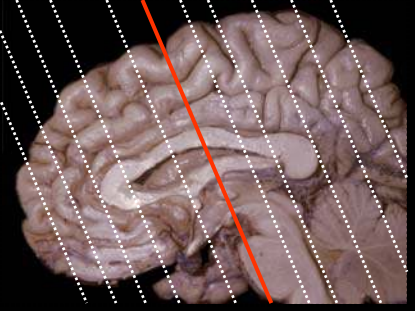

FLAD.COM

Corte posterocapsular de Jakob

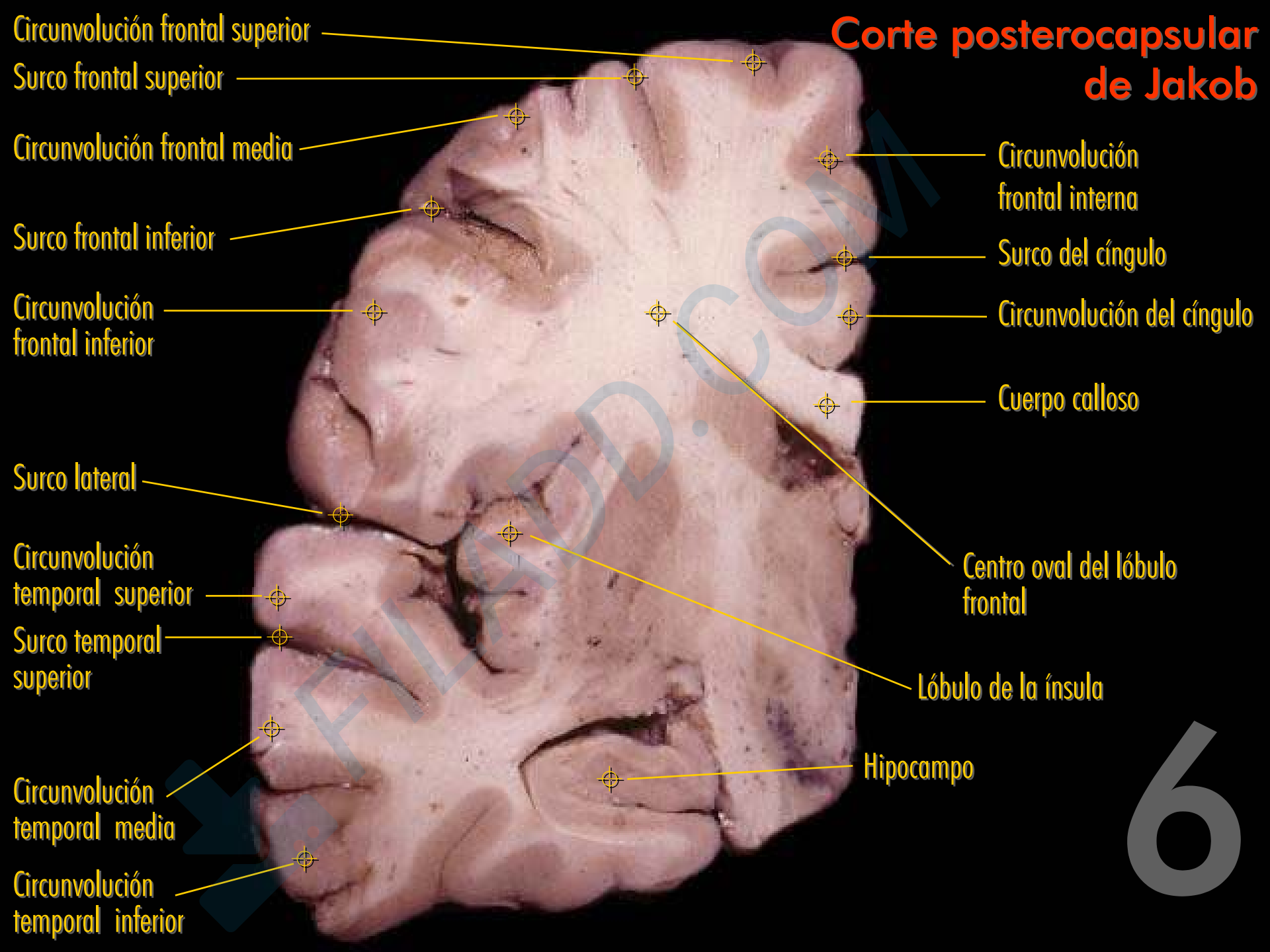

FLASD.COM

6

Corte posterocapsular de Jakob

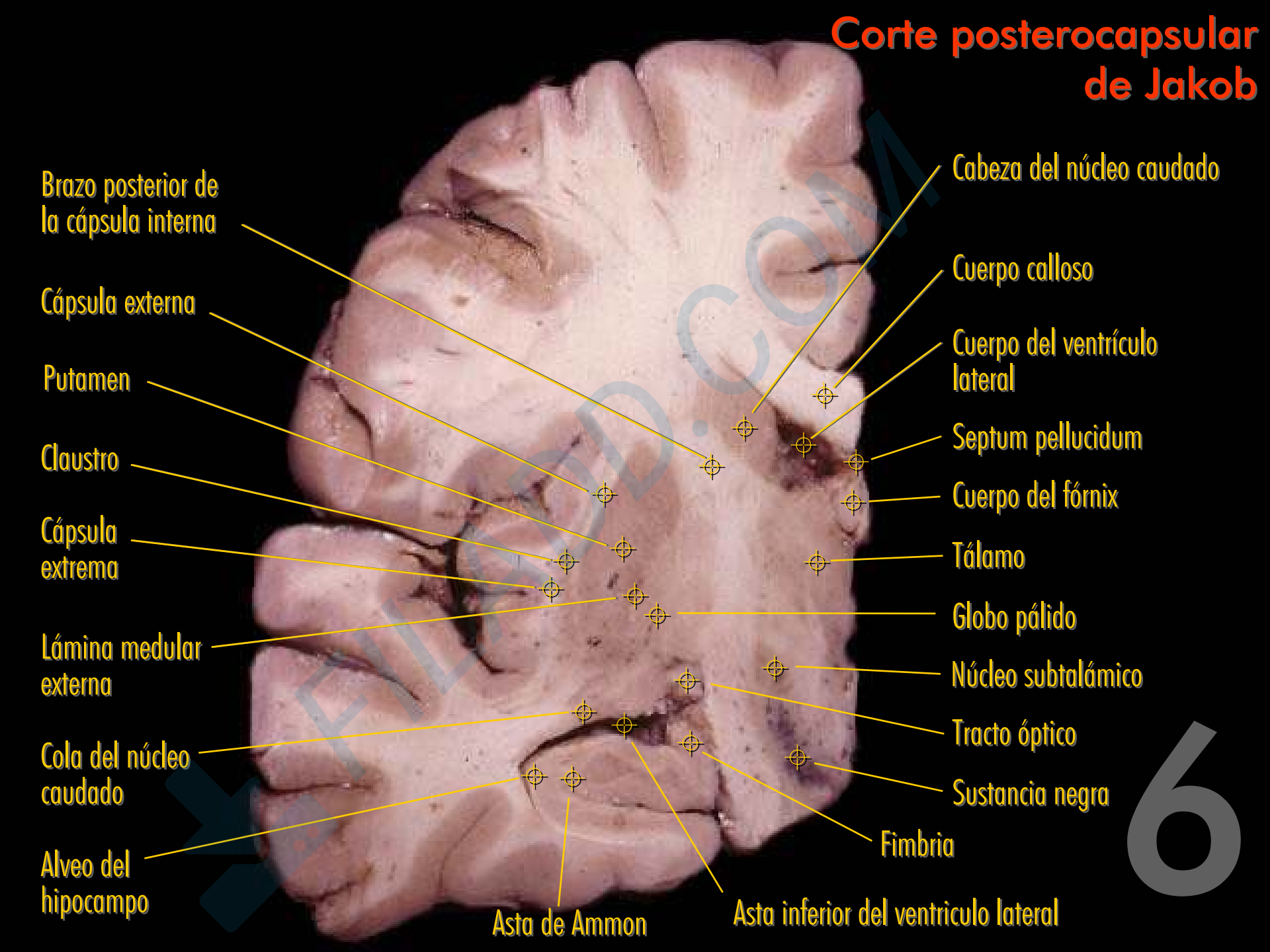

FREED.COM

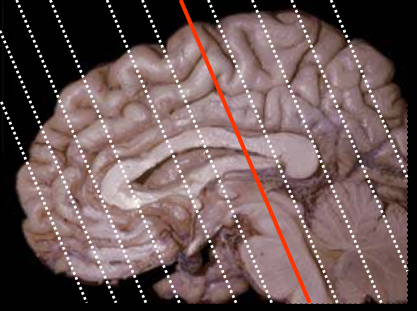

Corte retrolenticular de Jakob

FILADD.COM

Corte retrolenticular de Jakob

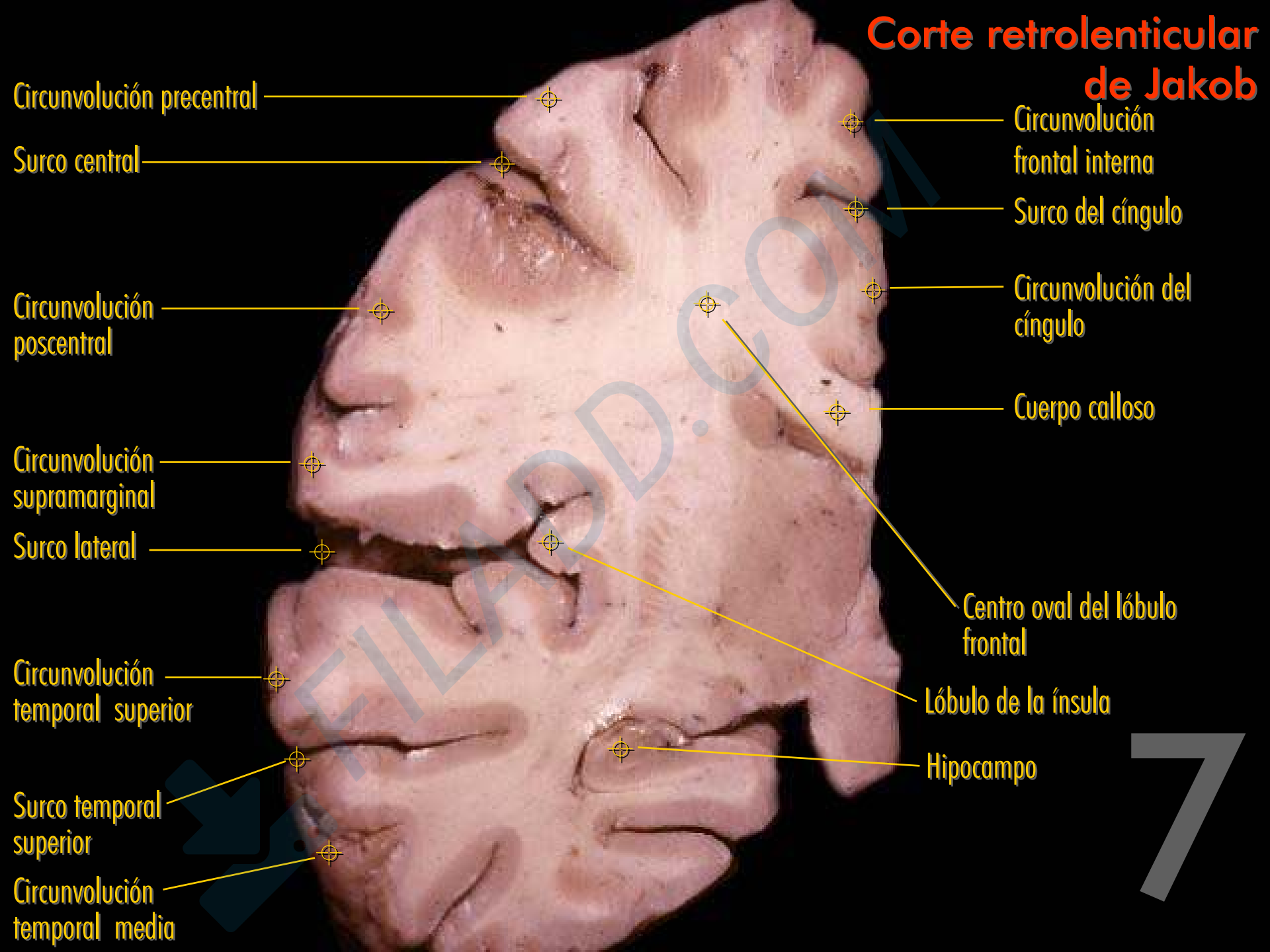

FILAD.COM

7

Corte retrolenticular de Jakob

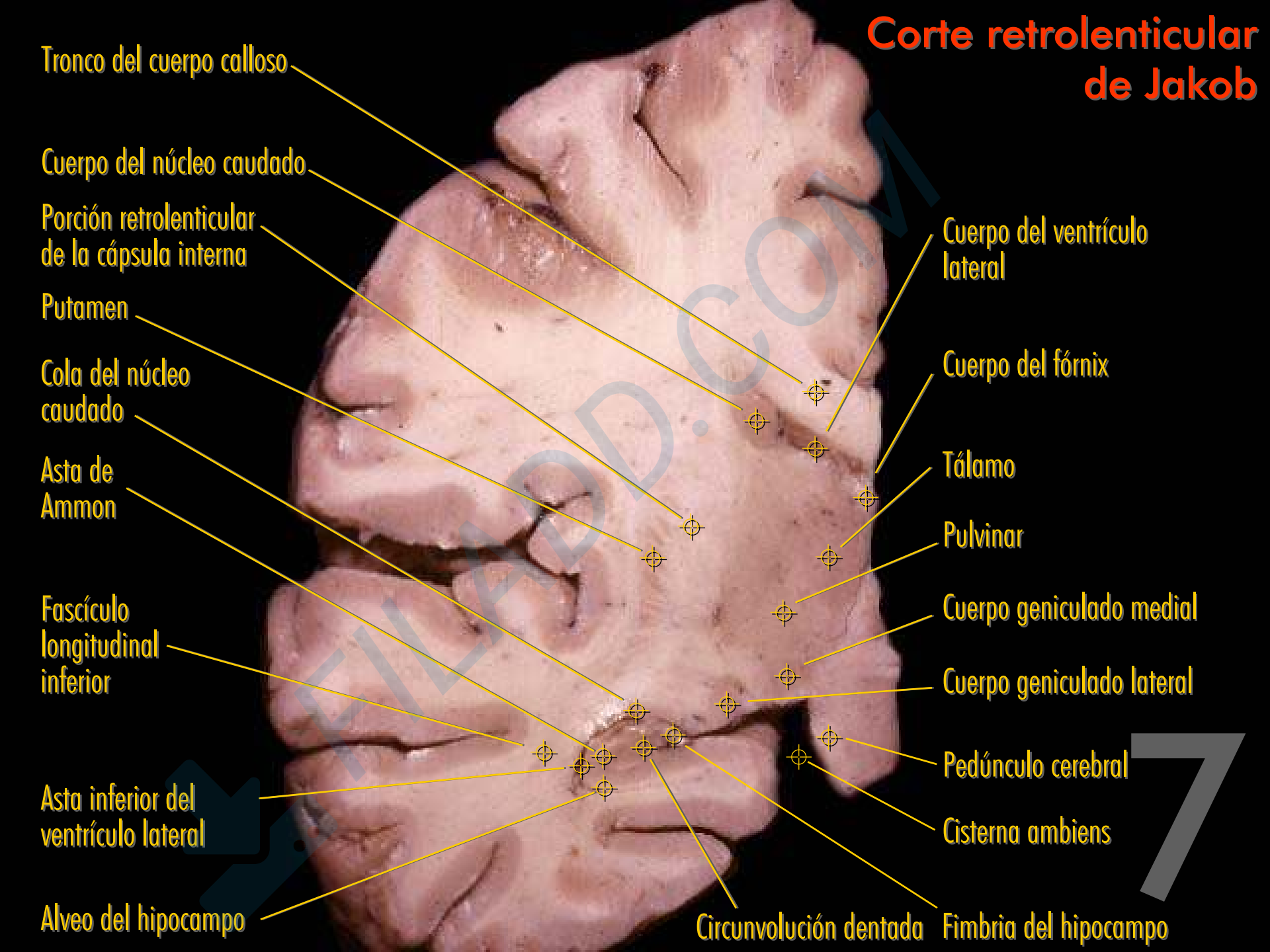

ELLAPD.COM

7

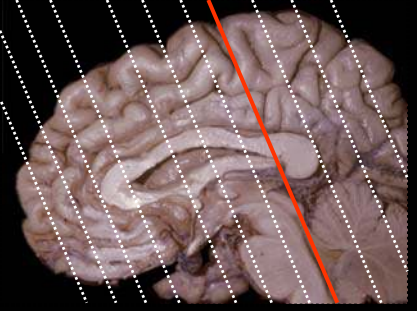

Corte del atrio de Jakob

FILADD.COM

Corte del atrio de Jakob

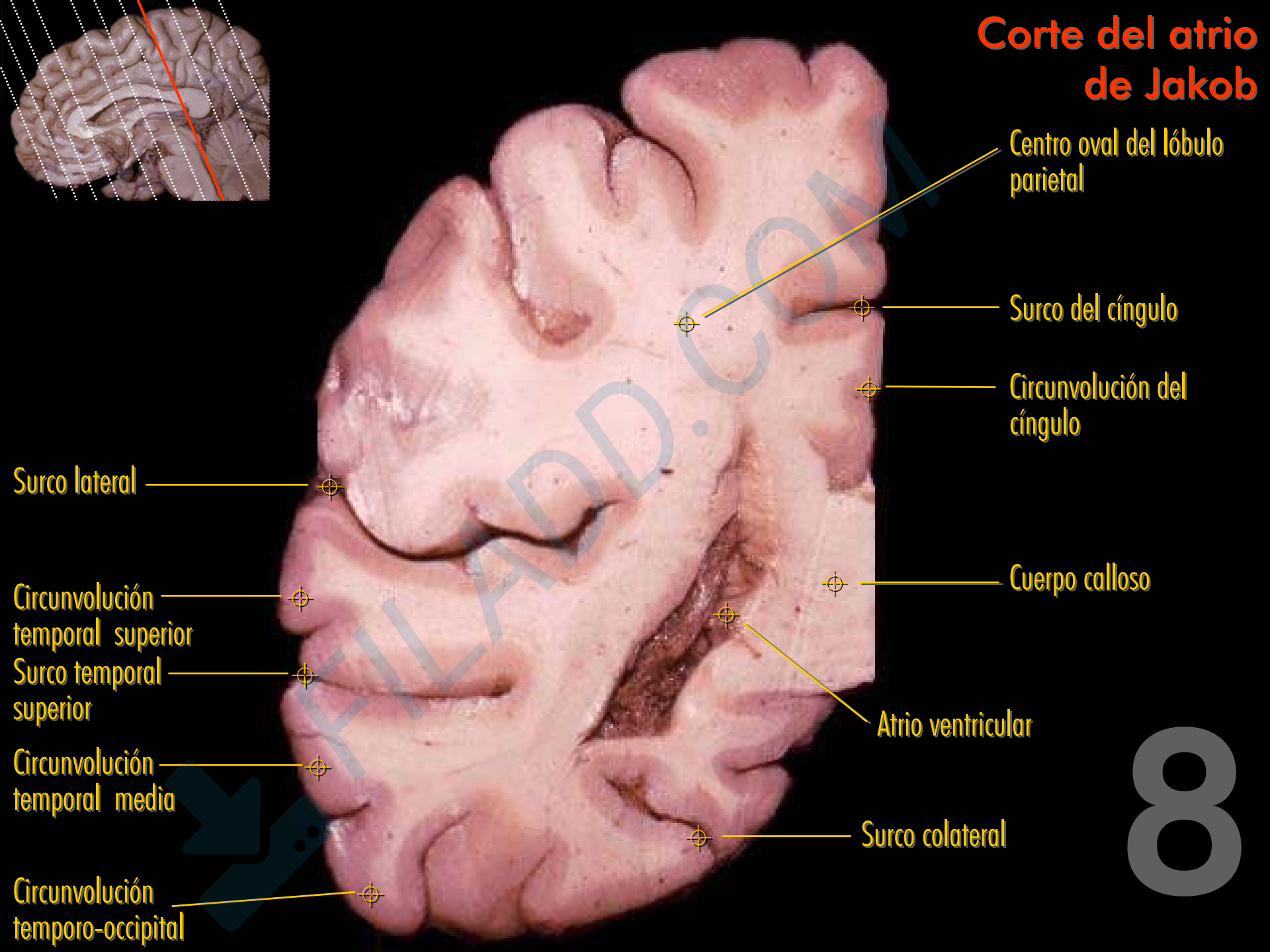

FILADD.COM

Corte del atrio de Jakob

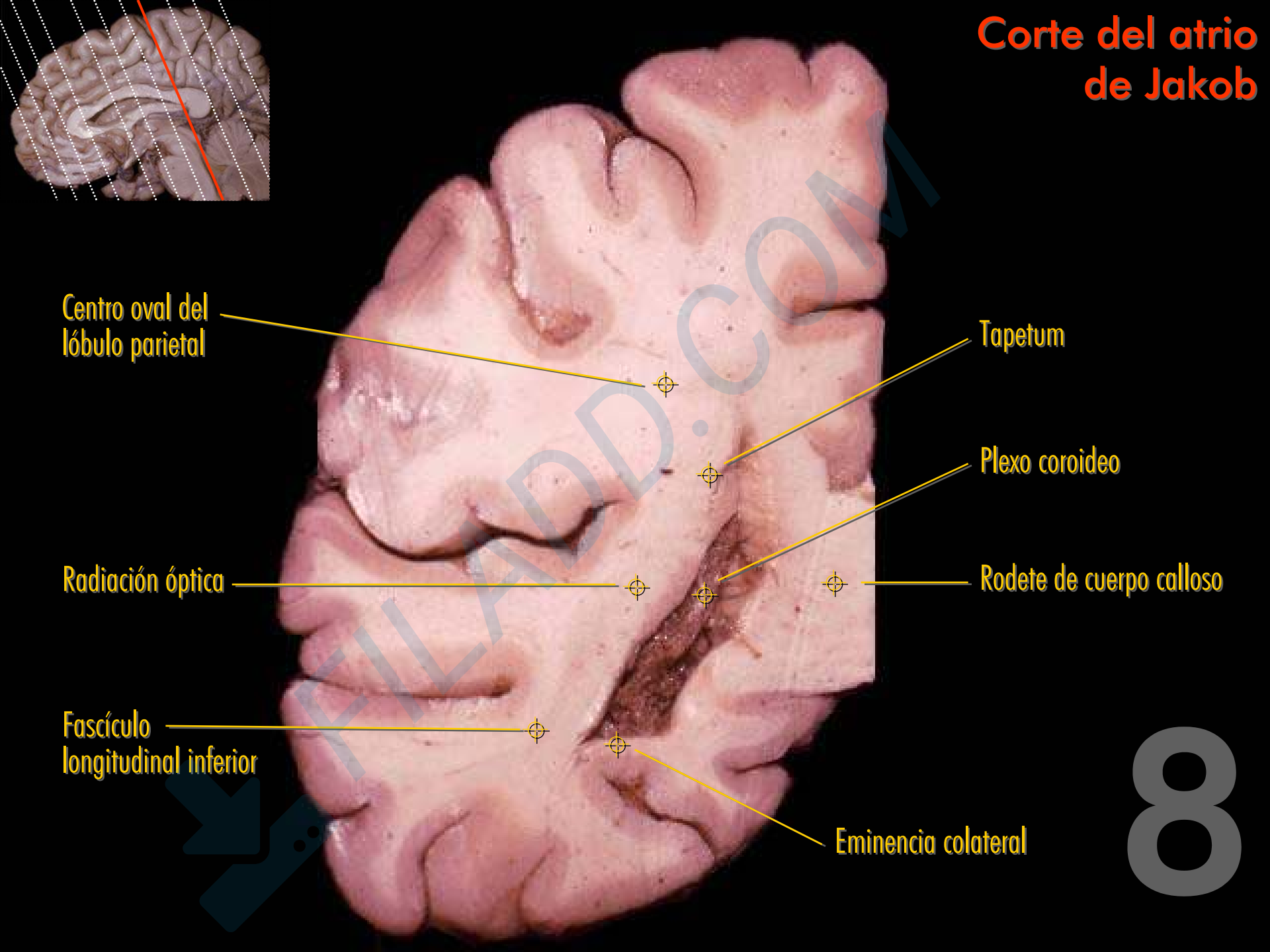

FILADD.COM

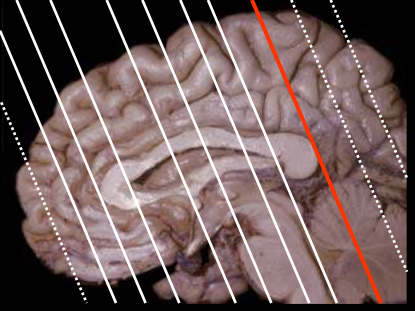

Corte retrocalloso de Jakob

FILADD.COM

Corte retrocalloso de Jakob

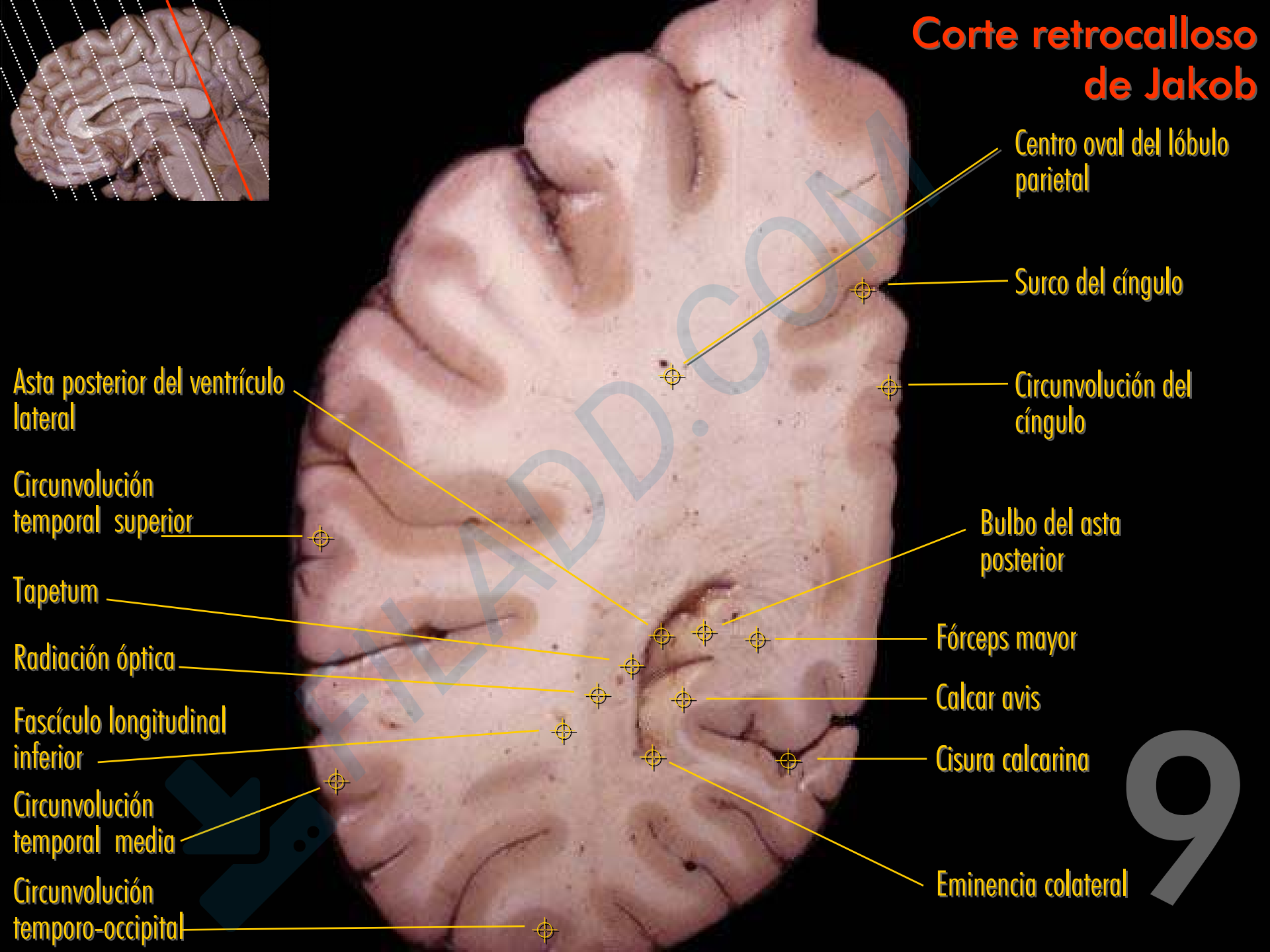

FILADD.COM

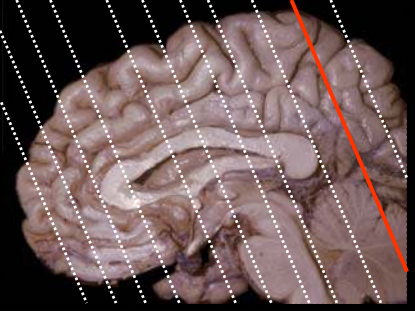

10

Corte parieto-occipital de Jakob

FILADD.COM

Corte parieto-occipital de Jakob

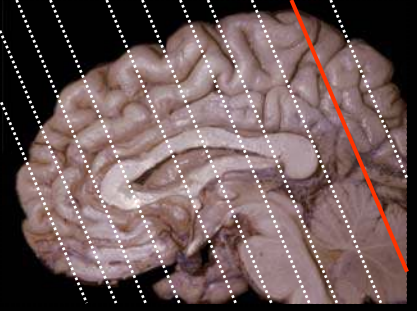

10

Lóbulo cuadrado

Centro oval del lóbulo parietal

Cisura calcarina

Tapetum

Radiación óptica

Fascículo longitudinal inferior

Asta posterior del ventrículo lateral

Cara inferior del lóbulo occipital

FILADD.COM

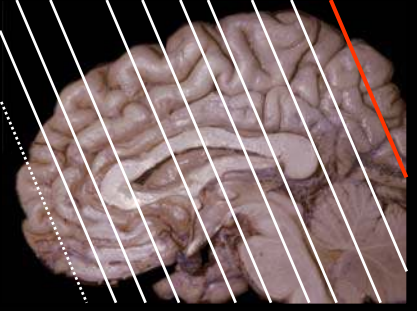

11

Corte occipital de Jakob

FILAD.COM

Corte occipital de Jakob

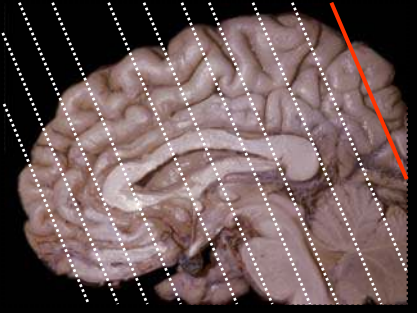

11

Cara externa del lóbulo occipital

Cuña

Cisura calcarina

Cara inferior del lóbulo occipital

FILAD.COM

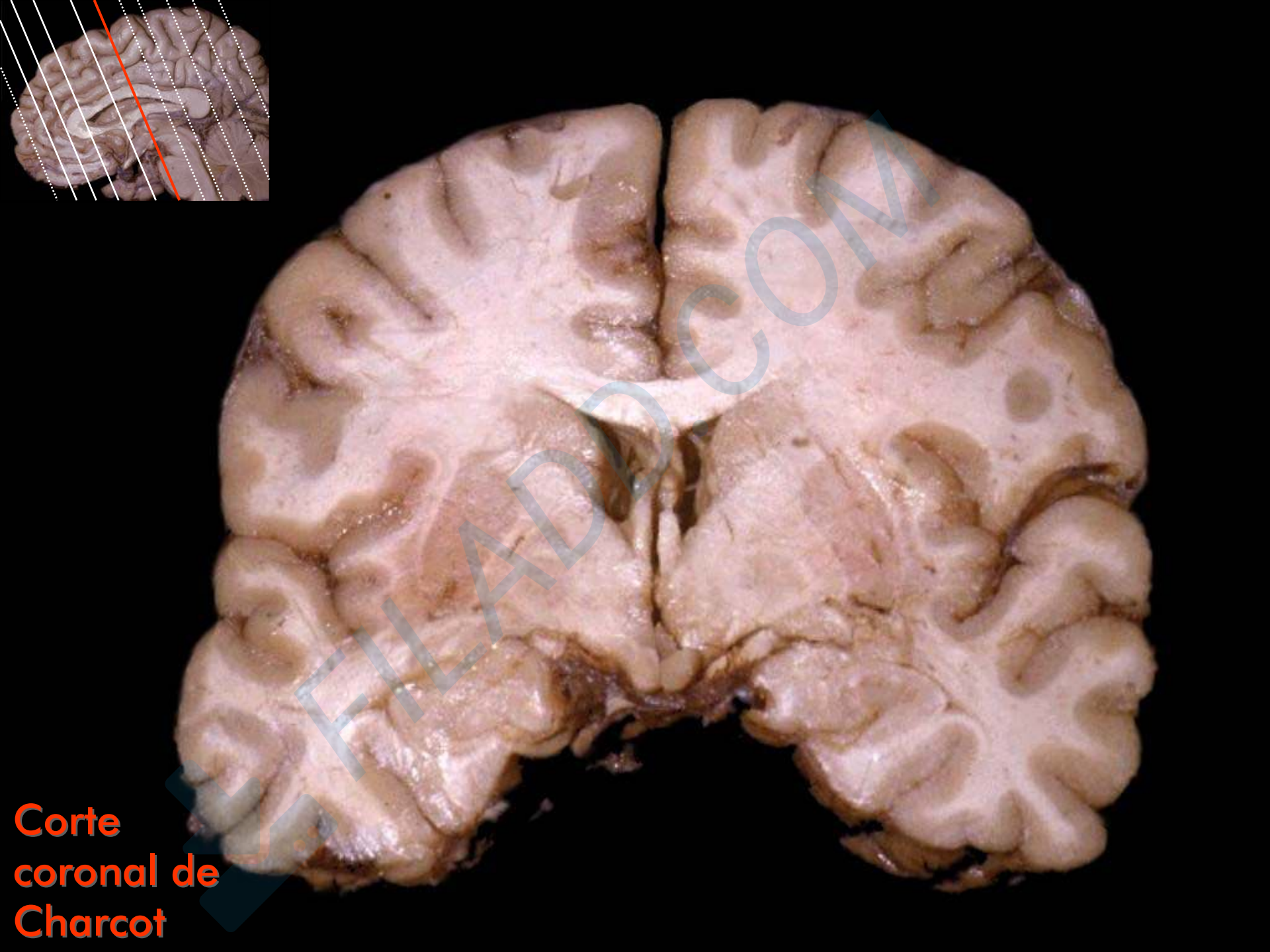
Corte
coronal de
Charcot

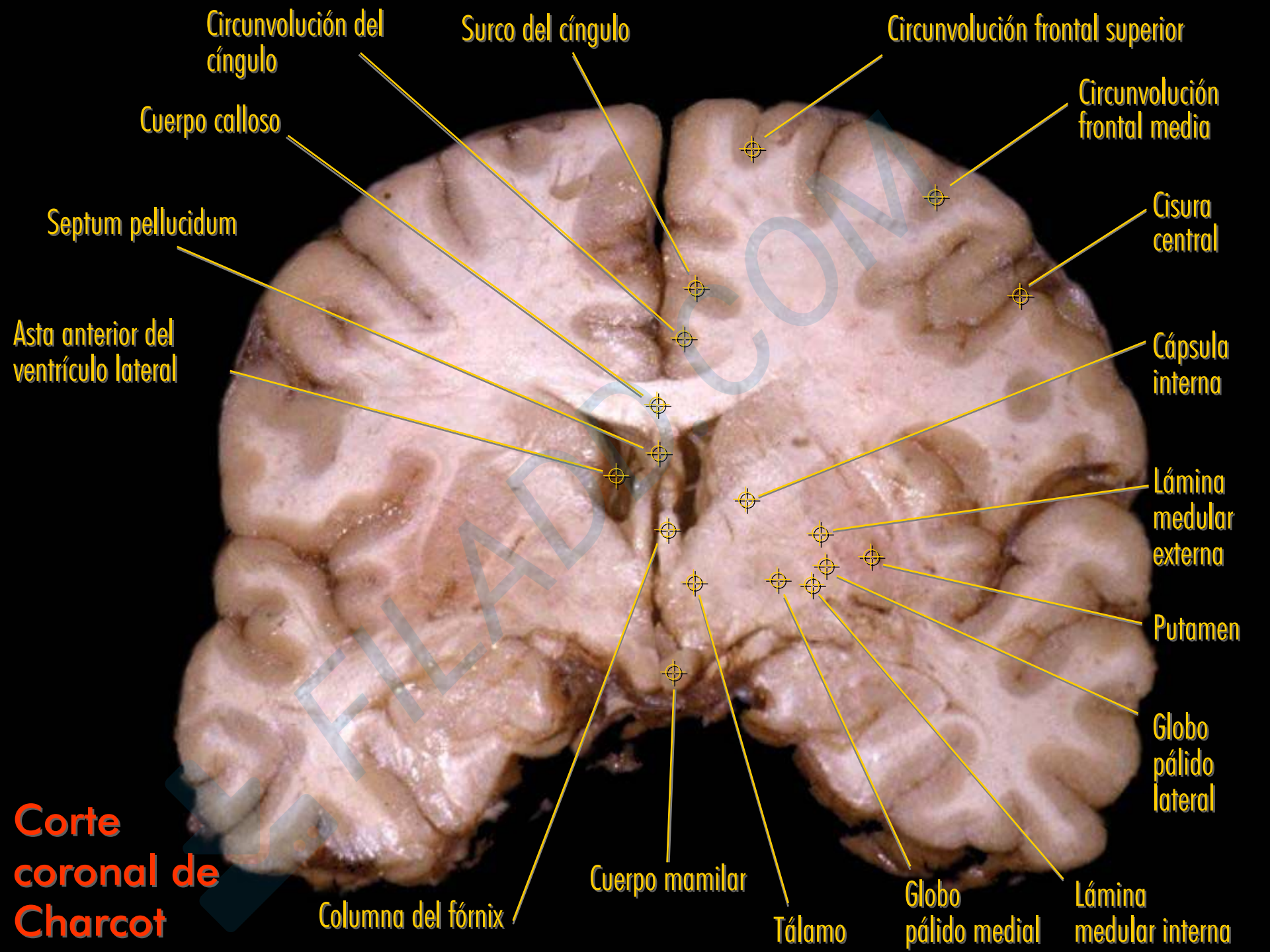
Circunvolución del cíngulo
Surco del cíngulo
Circunvolución frontal superior
Cuerpo calloso
Circunvolución frontal media
Septum pellucidum
Cisura central
Asta anterior del ventrículo lateral
Cápsula interna
Lámina medular externa
Putamen
Globo pálido lateral
Corte coronal de Charcot
Columna del fórnix
Cuerpo mamilar
Tálamo
Globo pálido medial
Lámina medular interna

Corte transversal de Flechsig

FILAD.COM

Corte transversal de Flechsig

Polo frontal

Brazo anterior de la cápsula interna

Lóbulo de la ínsula

Cápsula externa

Putamen

Cápsula extrema

Brazo posterior de la cápsula interna

Tálamo

Porción retrolenticular de la cápsula interna

Cola del núcleo caudado

Rodilla del cuerpo calloso

Asta anterior del ventrículo lateral

Cabeza del núcleo caudado

Rodilla de la cápsula interna

Claustro

Plexo coroideo

Rodete del cuerpo calloso

Atrio ventricular

Asta posterior del ventriculo lateral

Polo occipital

FILO.COM

Imágenes:

Luis N Ferreira
Eduardo Teragni
Eduardo A Pró
Valeria A Forlizzi

Bibliografía:

Atlas fotográfico de Anatomía Humana en CD-ROM.
Weber-Ferro Medios Interactivos.

http://www.wf.com.ar/anatomiahumana.htm

FILADD.COM

vforlizzi@medscape.com